



ASSOCIATION OF ORAL AND MAXILLOFACIAL SURGEONS OF INDIA TAMILNADU & PUDUCHERRY BRANCH



MAX FAC(T)S



09/03/2025

CAUTION CORNER!

The combination of a selective serotonin reuptake inhibitor (SSRI) with tramadol can result in serotonin syndrome, a syndrome characterised by neuromuscular excitation, autonomic nervous system excitation and altered mental state.

TOTAL INFERIOR BORDER OSTECTOMY VERSUS T-SHAPE GENIOPLASTY FOR CHIN NARROWING

- Wang et al. conducted a retrospective study to compare the indications and outcomes of total inferior border ostectomy (Group-1) and T-shape genioplasty (Group-2) for chin narrowing combined with mandibular contouring.
- Although the postoperative lower to mid-facial height ratios were similar in the two groups, both the preoperative and postoperative chin width to lower facial height ratios were lower in group 1.
- A larger amount of chin narrowing, as well as better chin symmetry were observed in group 1.
- They concluded that compared to T-shape genioplasty, the total inferior border ostectomy is well suited for a longer, wider, and more asymmetrical chin.



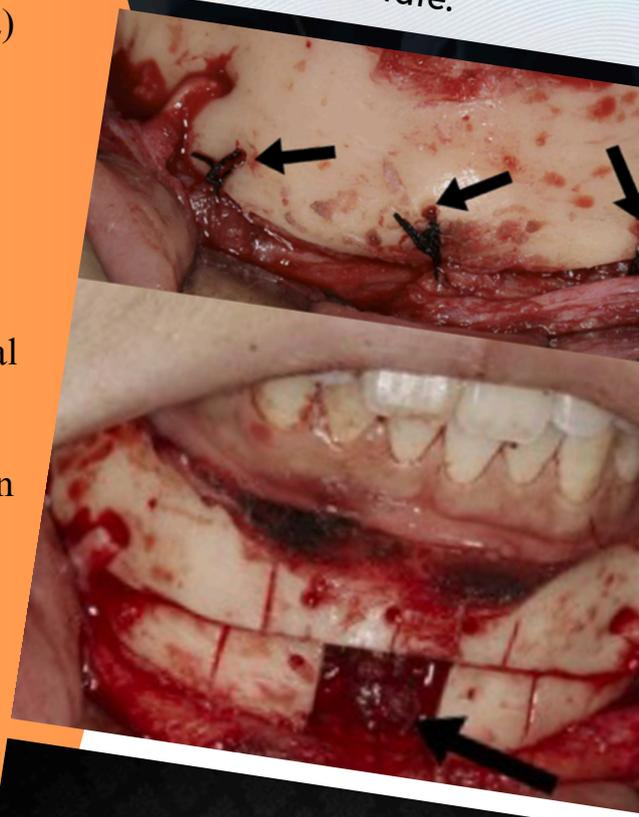

Reference: <https://pubmed.ncbi.nlm.nih.gov/35597670/>

DID YOU KNOW?



Women are more rational than men because of a comparatively thicker cerebral cortex.

Dr. Janani Anandkumar
Maxfac(t)s Editor

Dr. S. Jimson
President

Dr. K Arun Kumar
Hon. State Secretary